Owner's Copy

# **PennHIP Report**

Referring Veterinarian: Dr Joshua Schulz Clinic Name: Steamboat Animal Hospital Email: steamboatanimalhospital@hotmail.com Clinic Address: 6531 Sexton Drive NW

Olympia, WA 98502

Phone:

Fax: (360) 866-9669

#### **Patient Information**

Client: Hoekema, Cinnamon Tattoo Num:

Patient Name: Leia Patient ID: 117553

Reg. Name: Moonlit Acres Hoekema Registration Num: SS36072201

Homestead Leia Rae

PennHIP Num: 187660 Microchip Num: 956000015043016

Species: Canine Breed: GOLDEN RETRIEVER

Date of Birth: 09 Apr 2022 Age: 12 months

Sex: Female Weight: 58.8 lbs/26.7 kgs
Date of Study: 16 Apr 2023 Date Submitted: 16 Apr 2023

Date of Report: 17 Apr 2023

### Findings

Distraction Index (DI): Right DI = 0.27, Left DI = 0.32.

Osteoarthritis (OA): No radiographic evidence of OA for either hip.

Cavitation/Other Findings: No cavitation present.

## Interpretation

Distraction Index (DI): The laxity ranking is based on the hip with the greater laxity (larger DI). In this case the DI used is 0.32.

OA Risk Category: The DI is between 0.31 and 0.49. This patient is at mild risk for hip OA.

Distraction Index Chart:

#### **GOLDEN RETRIEVER**

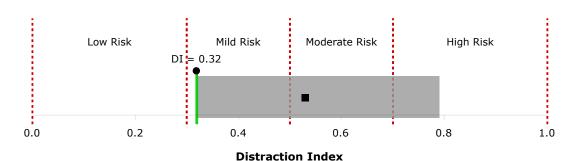

**BREED STATISTICS:** This interpretation is based on a cross-section of 25429 canine patients of the GOLDEN RETRIEVER breed in the AIS PennHIP database. The gray strip represents the central 90% range of DIs (0.32 - 0.79) for the breed. The breed average DI is 0.53 (solid square). The patient DI is the solid circle (0.32).

**SUMMARY:** The degree of laxity (DI = 0.32) ranks the hip within the tightest 5% of DIs for the breed. This amount of hip laxity places the hip at a mild risk to develop hip OA. **No radiographic evidence of OA for either hip.**